

1/26

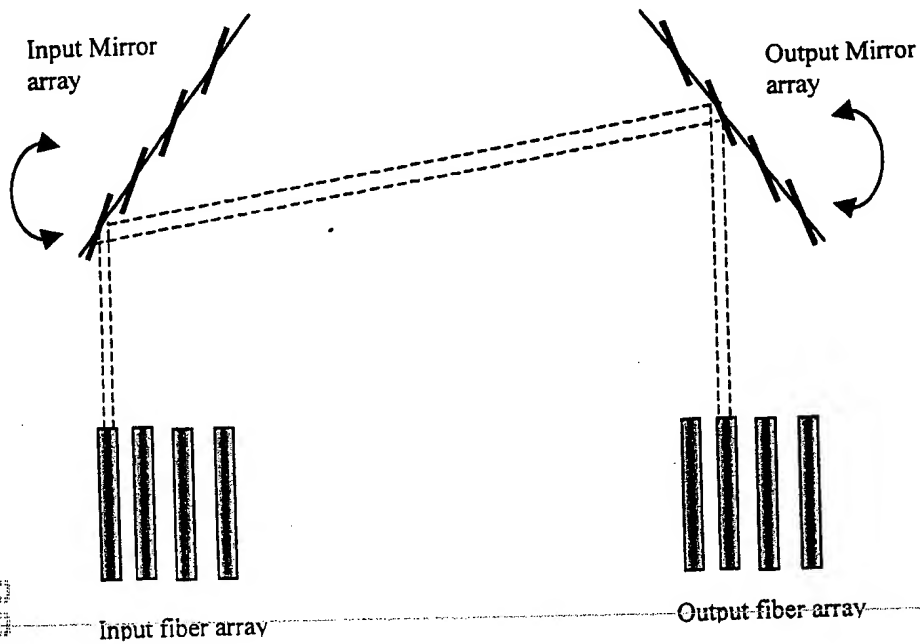

Fig.1
(Prior Art)

Fig. 2
(Prior Art)



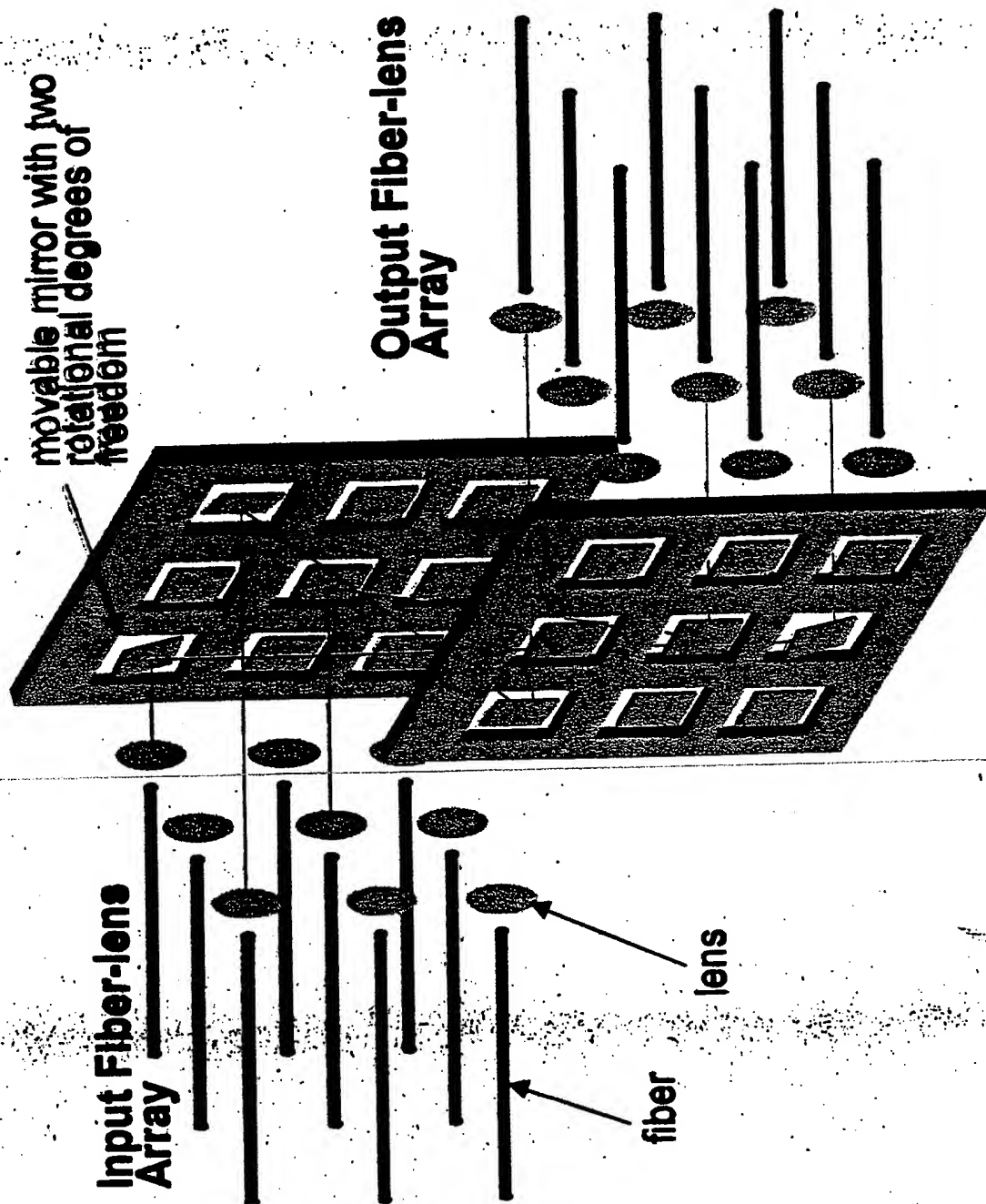

3/26

Fig. 3

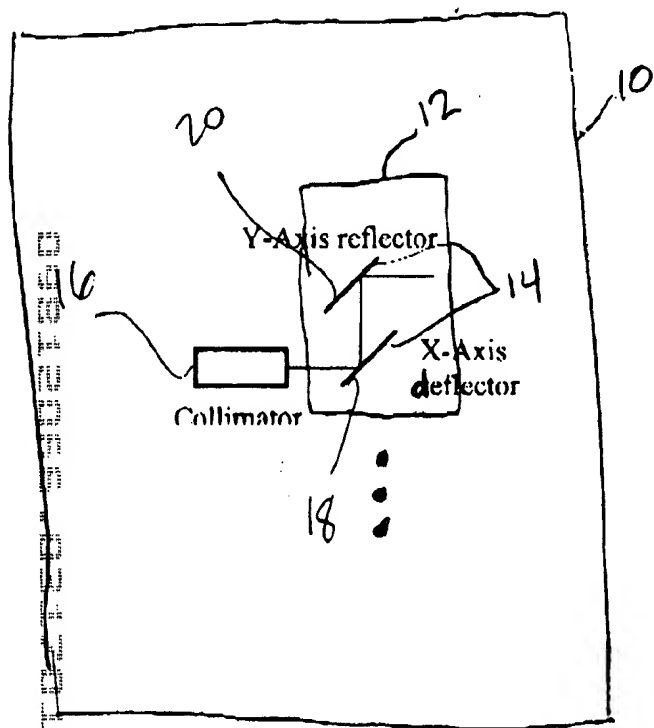

Fig 4.



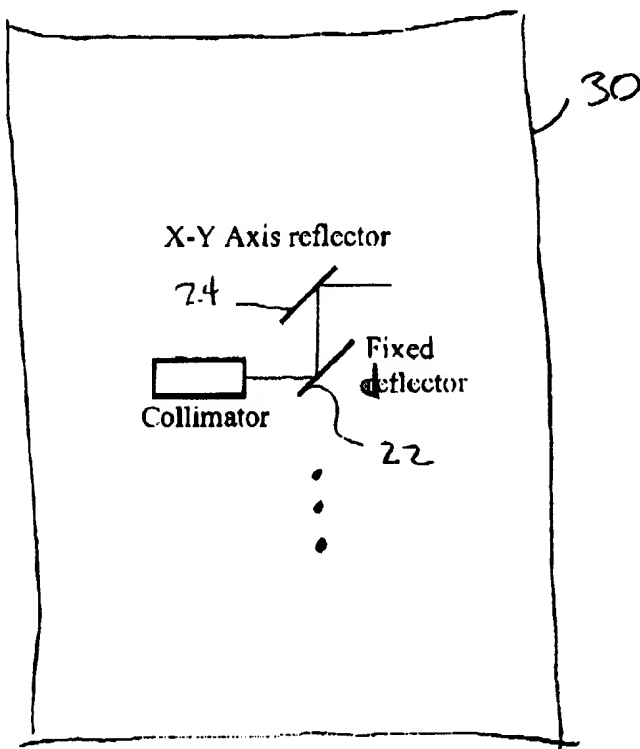

4/2/6

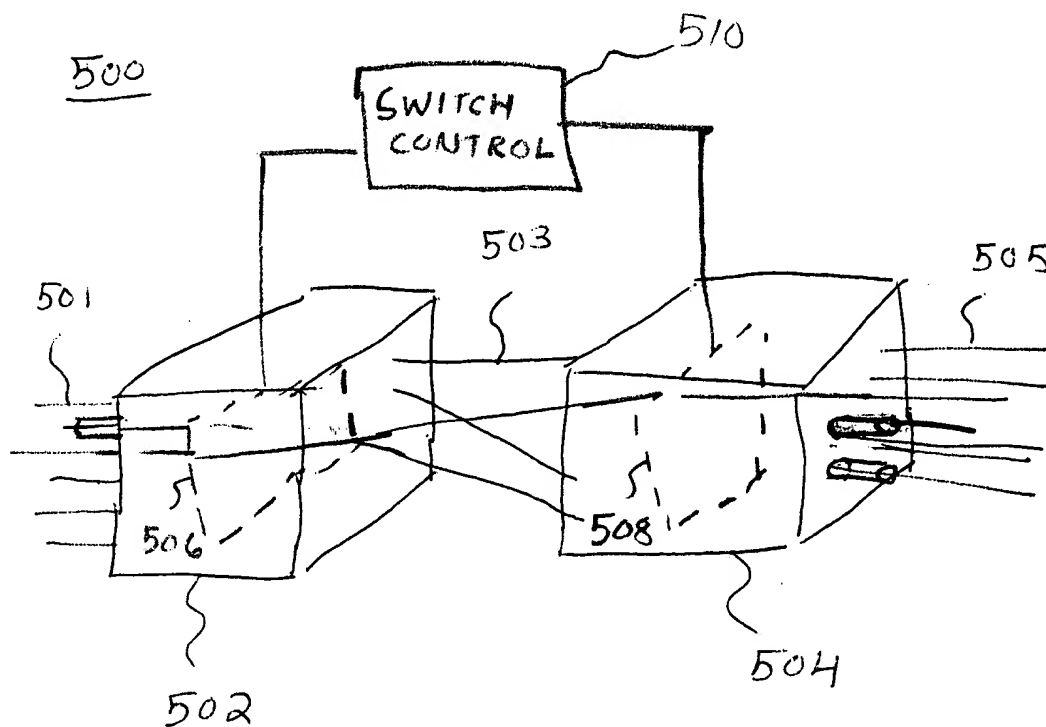

Fig. 5

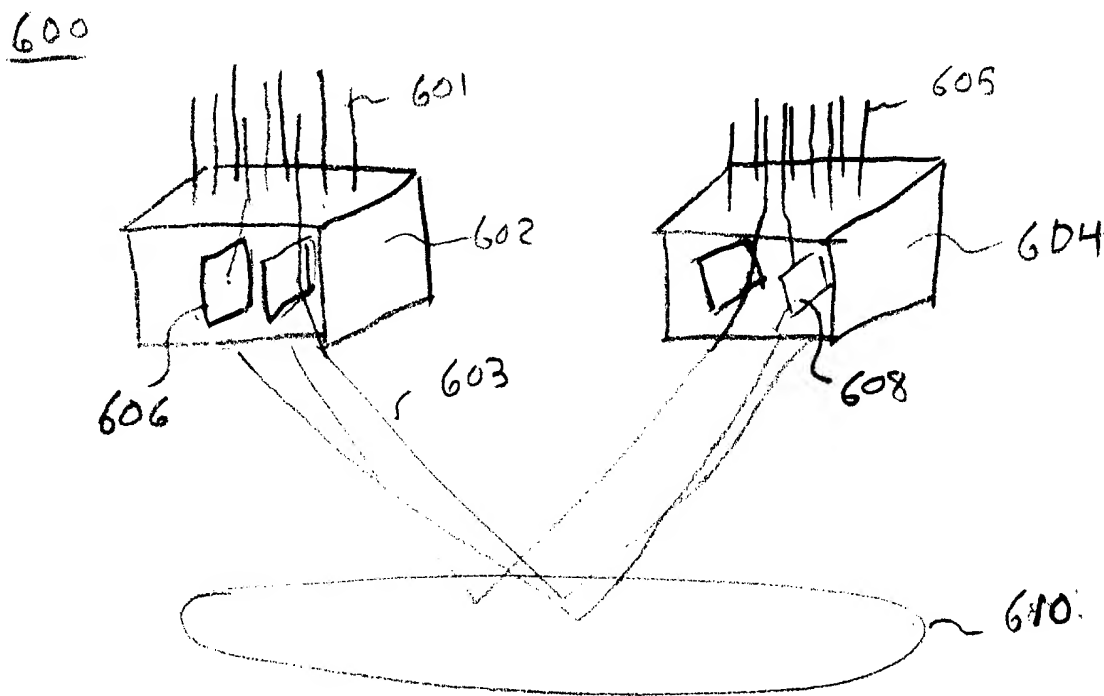

Fig. 6 A

620

622

624

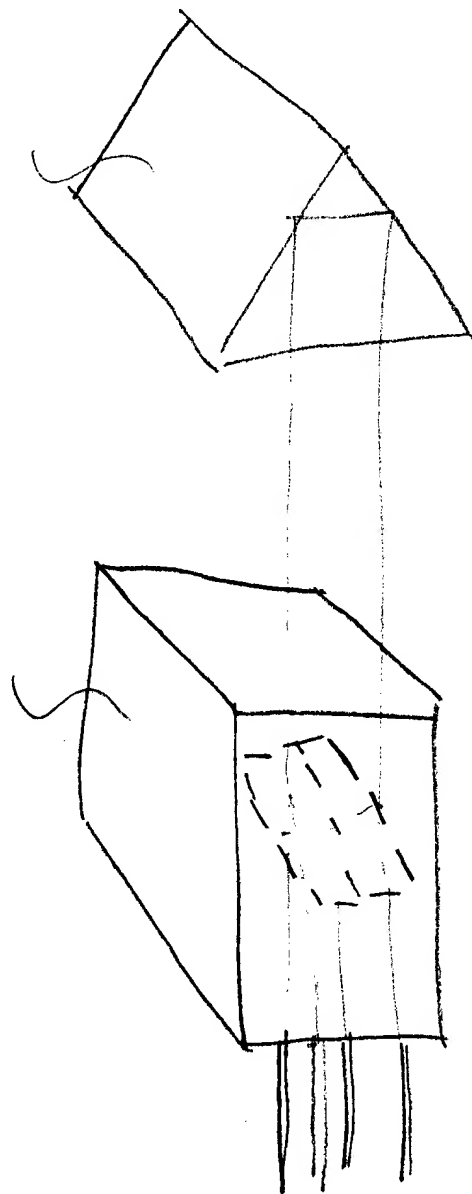

Fig 6B

700

6/26

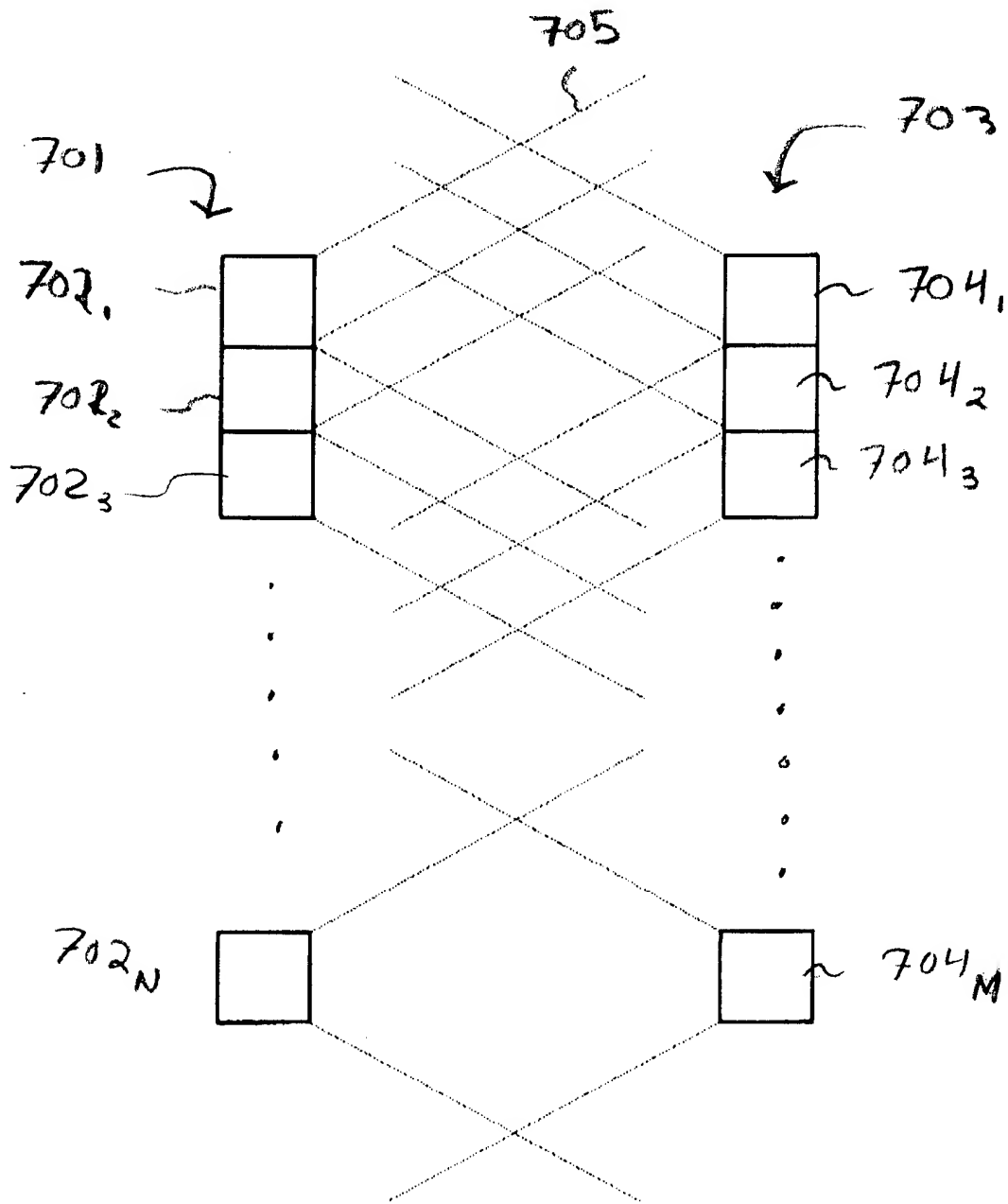

Fig. 7A

RECEIVED

7/26

710



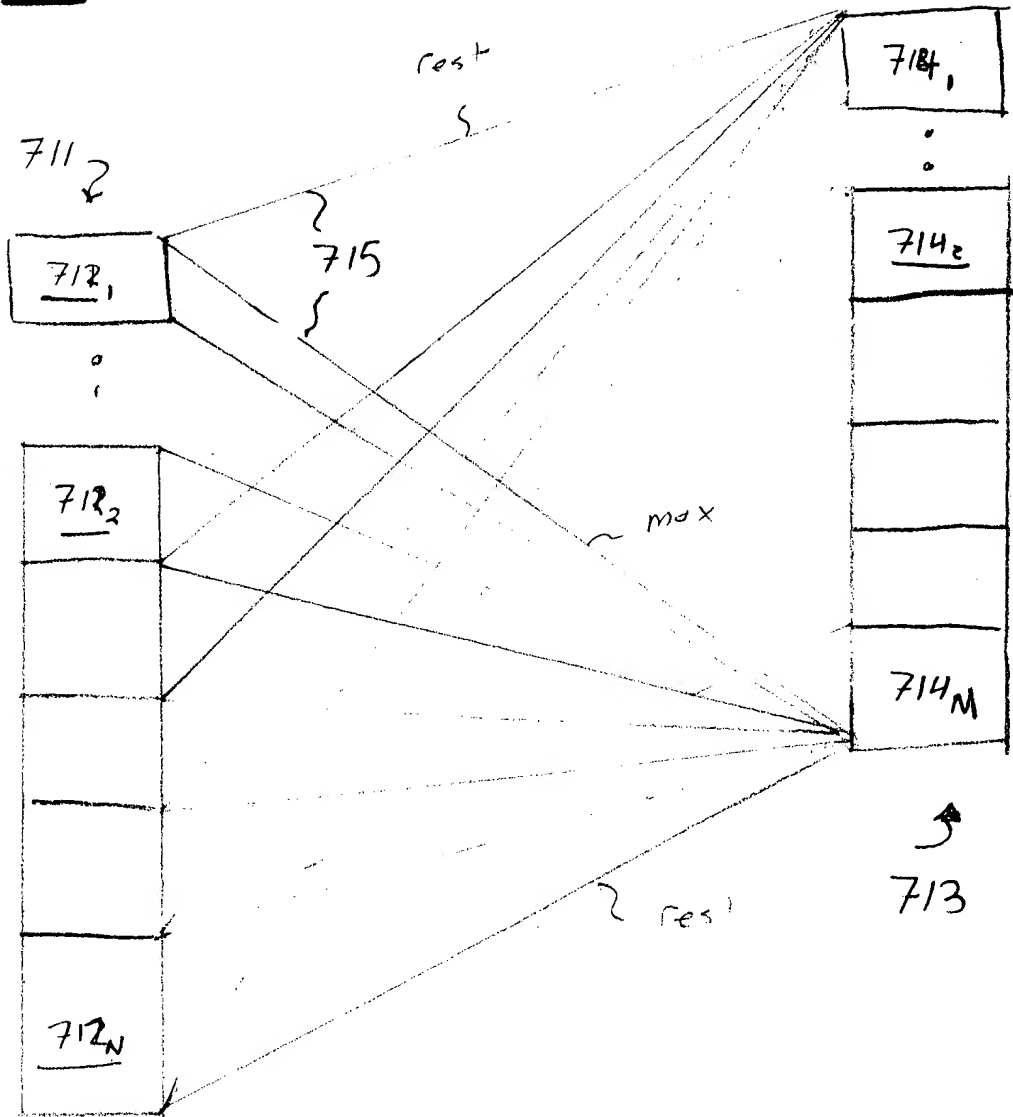

9/26

730

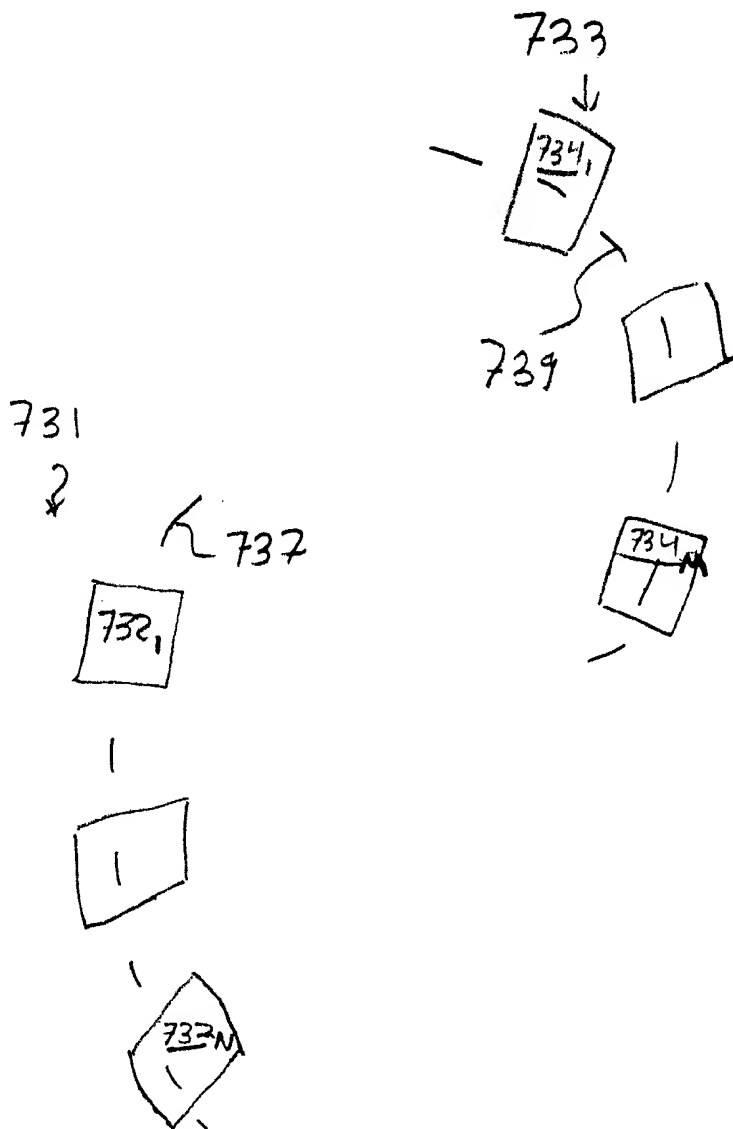

Fig. 7D

10/26

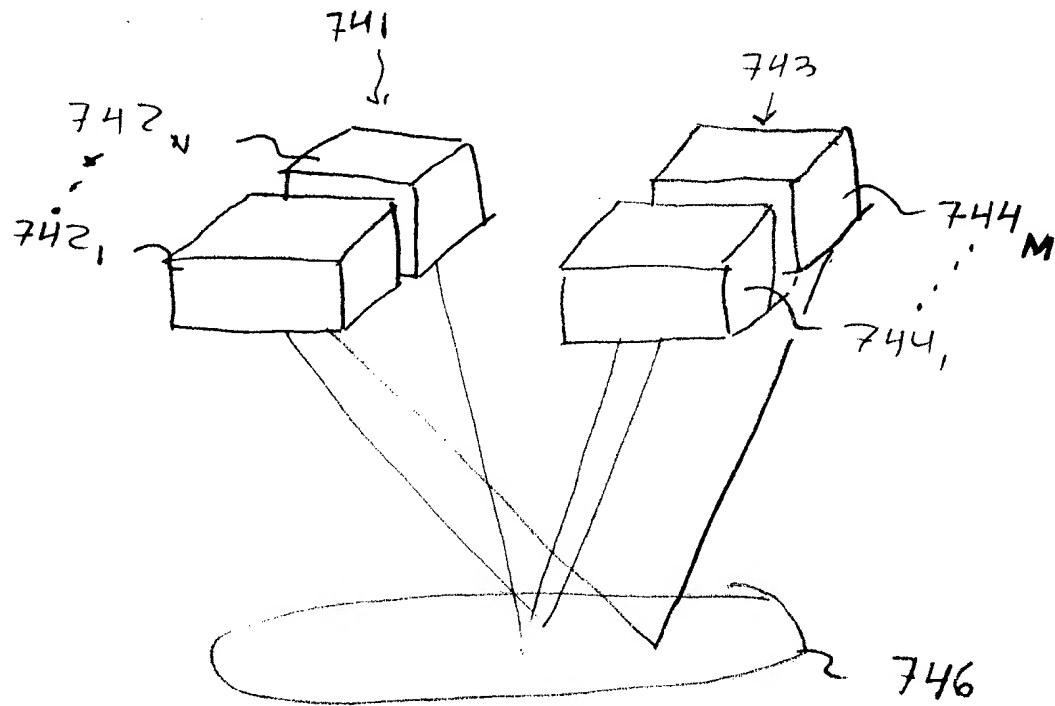

Fig. 7E

11/26

750

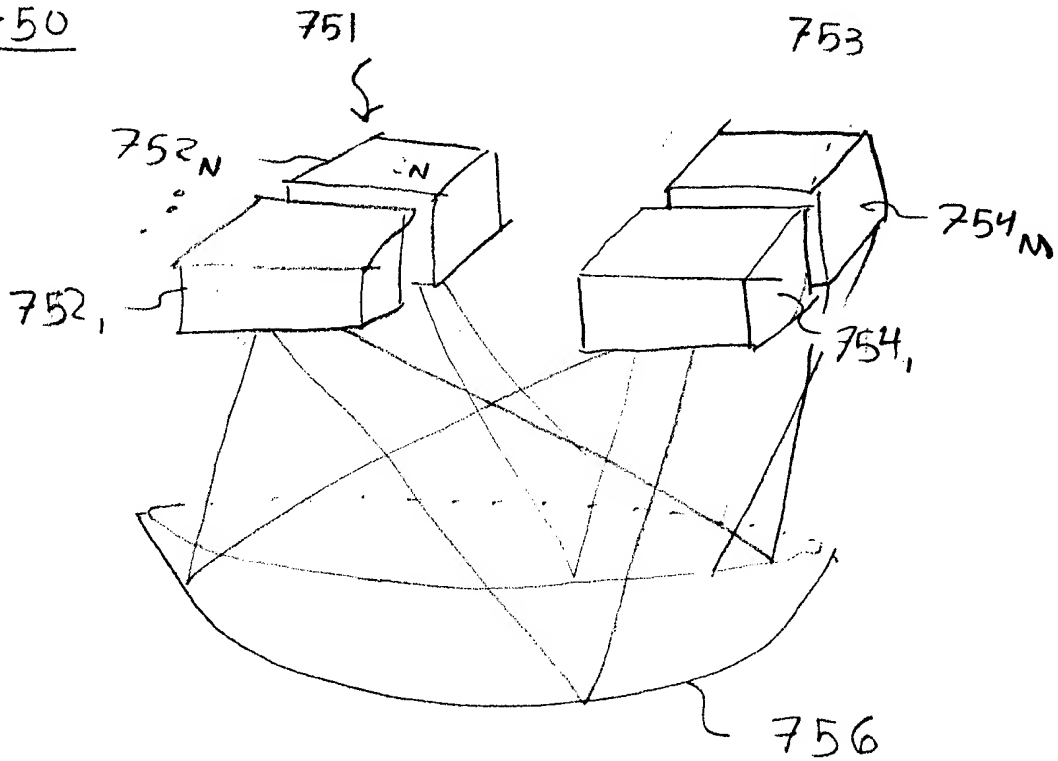

Fig. 7F

760

12/26

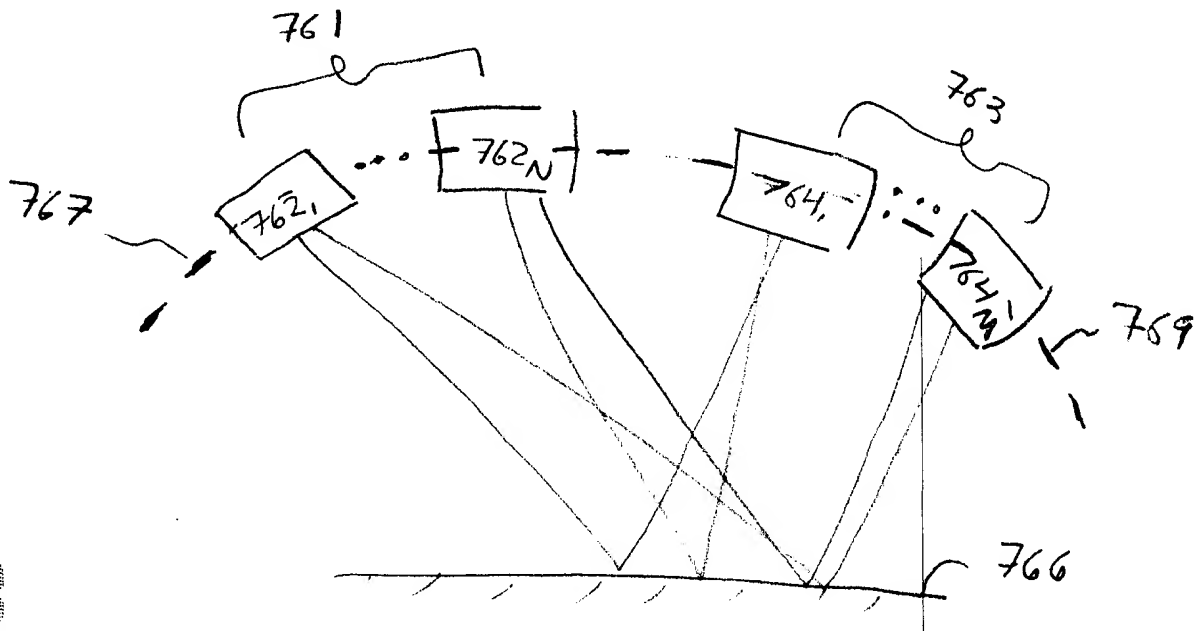

Fig. 7F

770

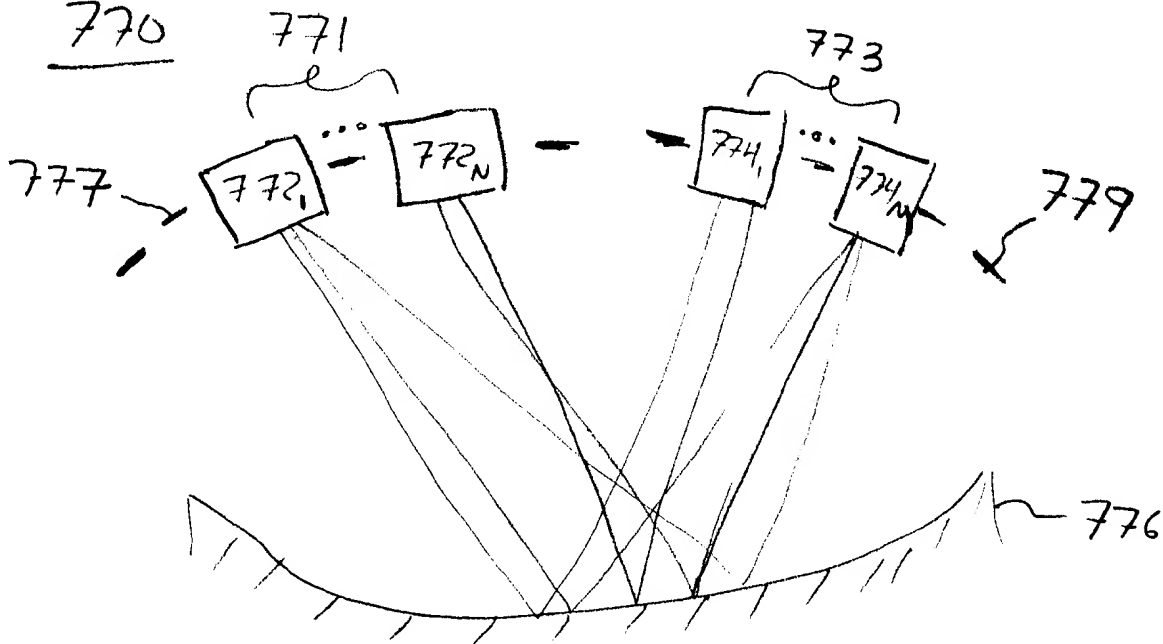

Fig. 7H

13/26

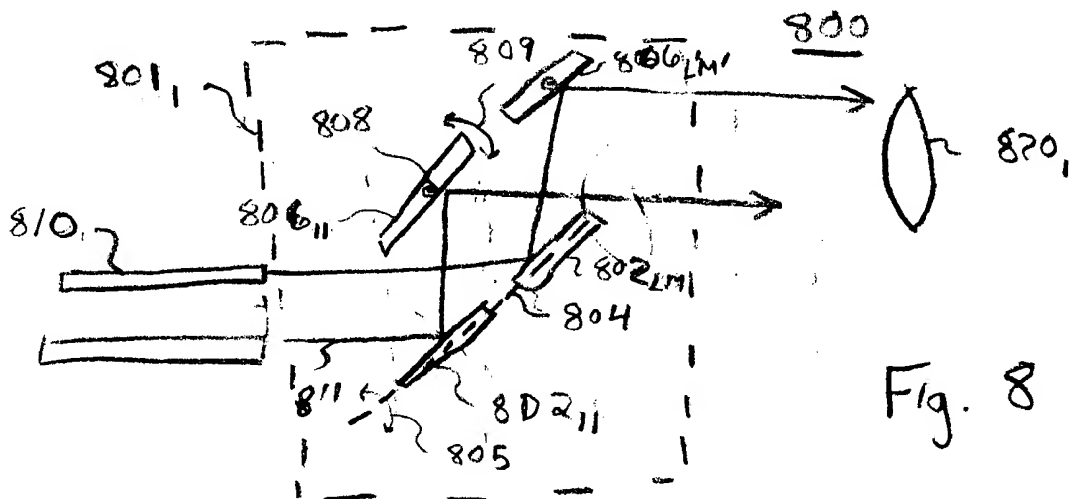

Fig. 8

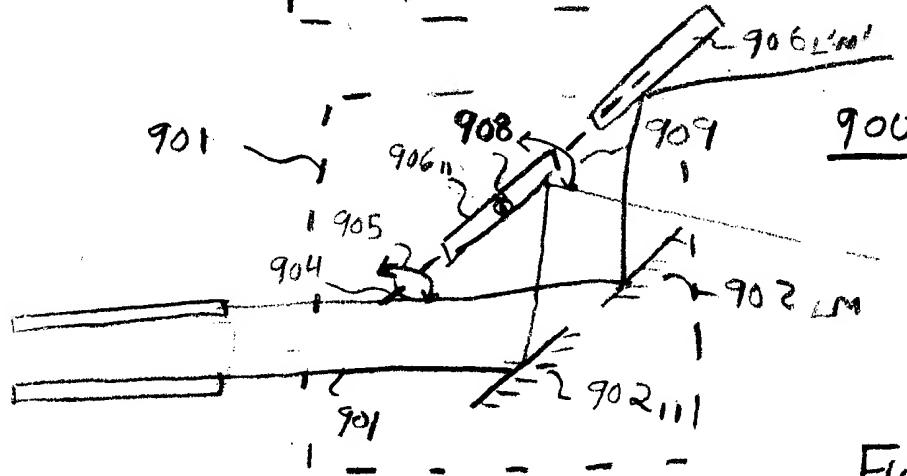

Fig. 9



2025 RELEASE UNDER E.O. 14176

1000

14/26

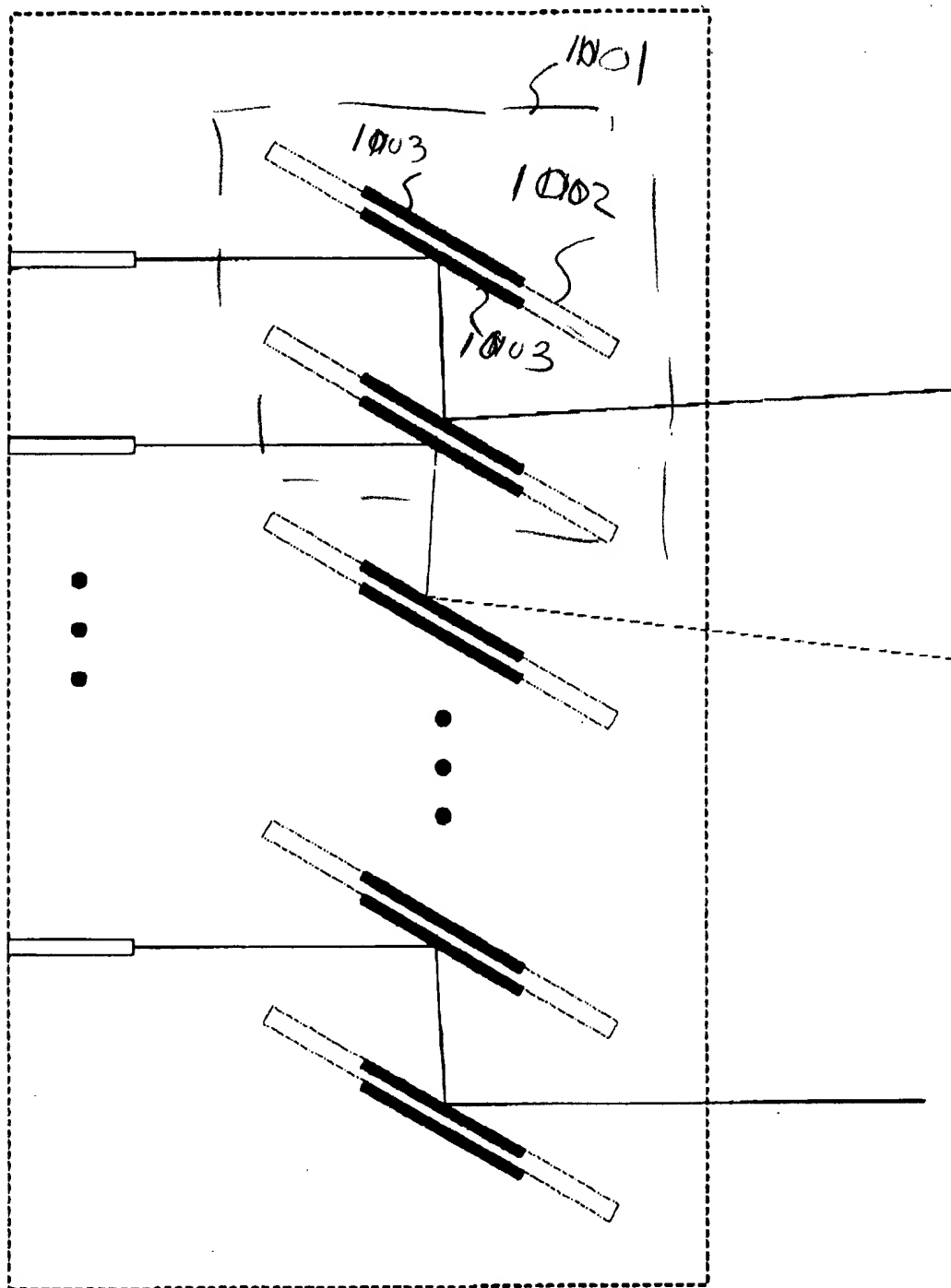

Fig. 10

15/26

1100

1101

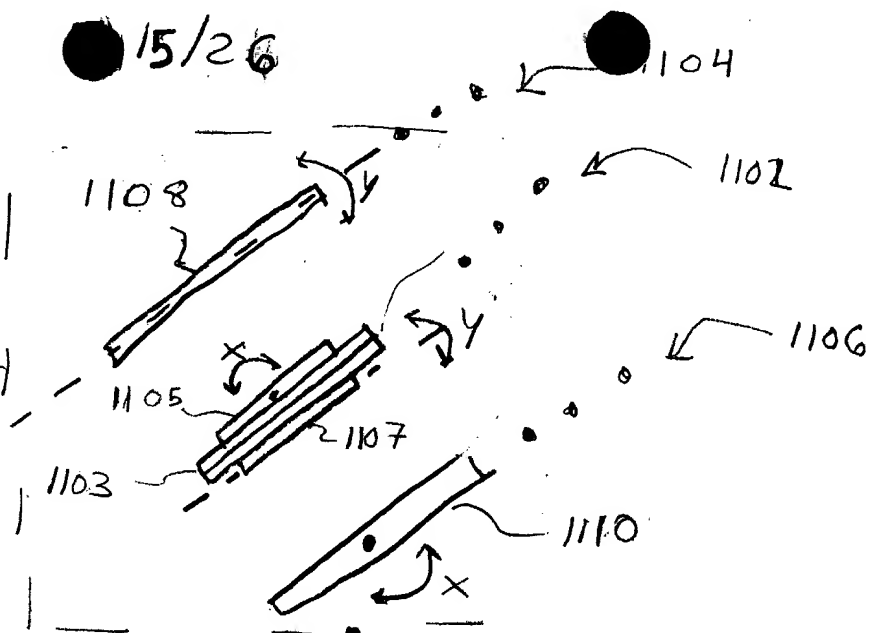

Fig. 11

1201

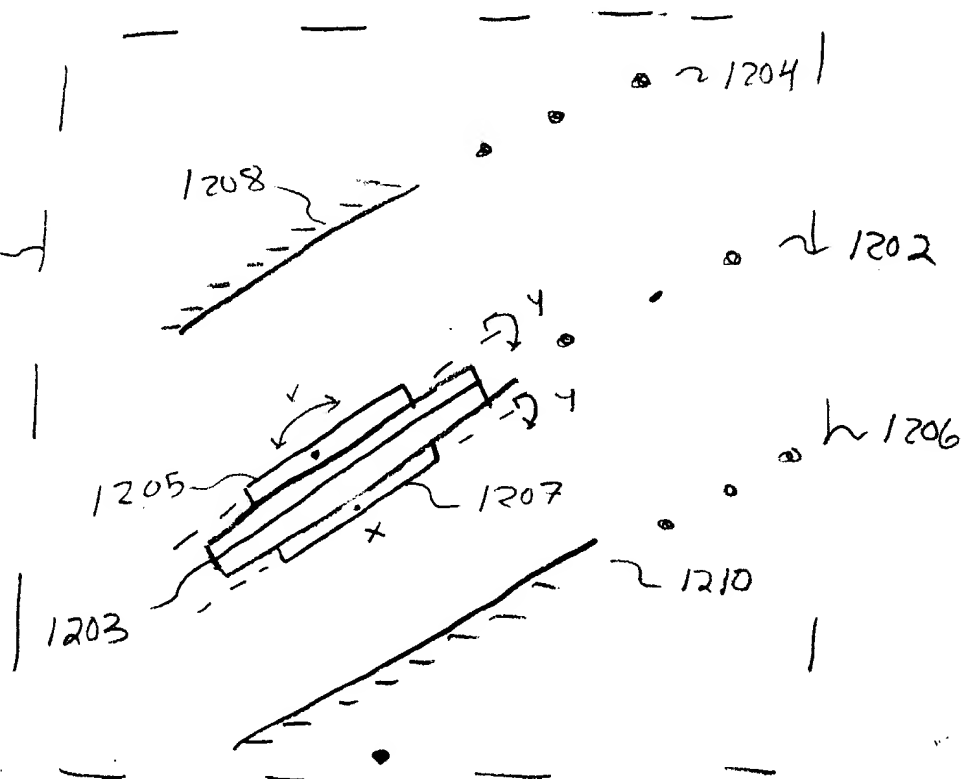

Fig. 12

16/26

1300

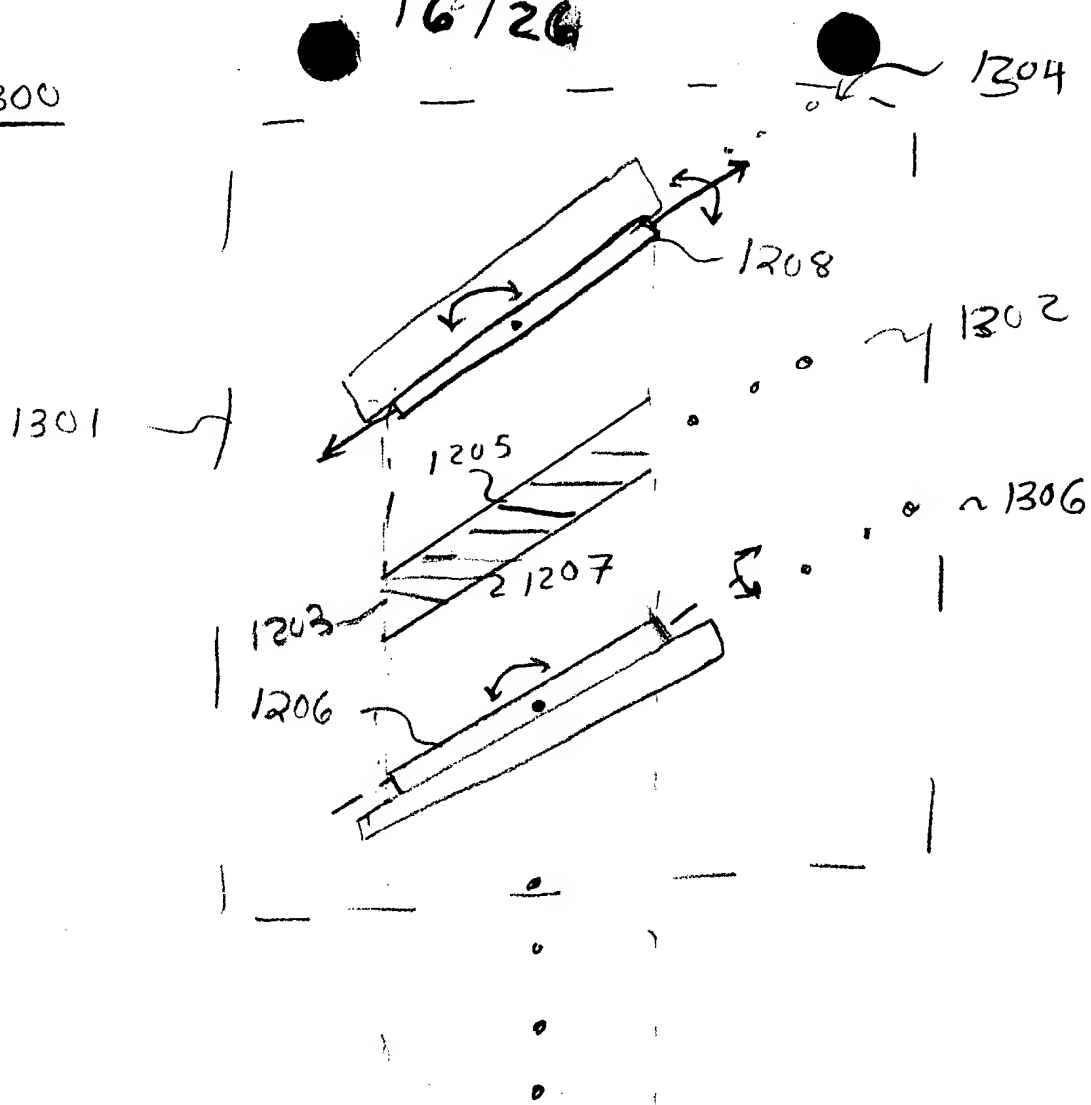

FIG. 13

17/26

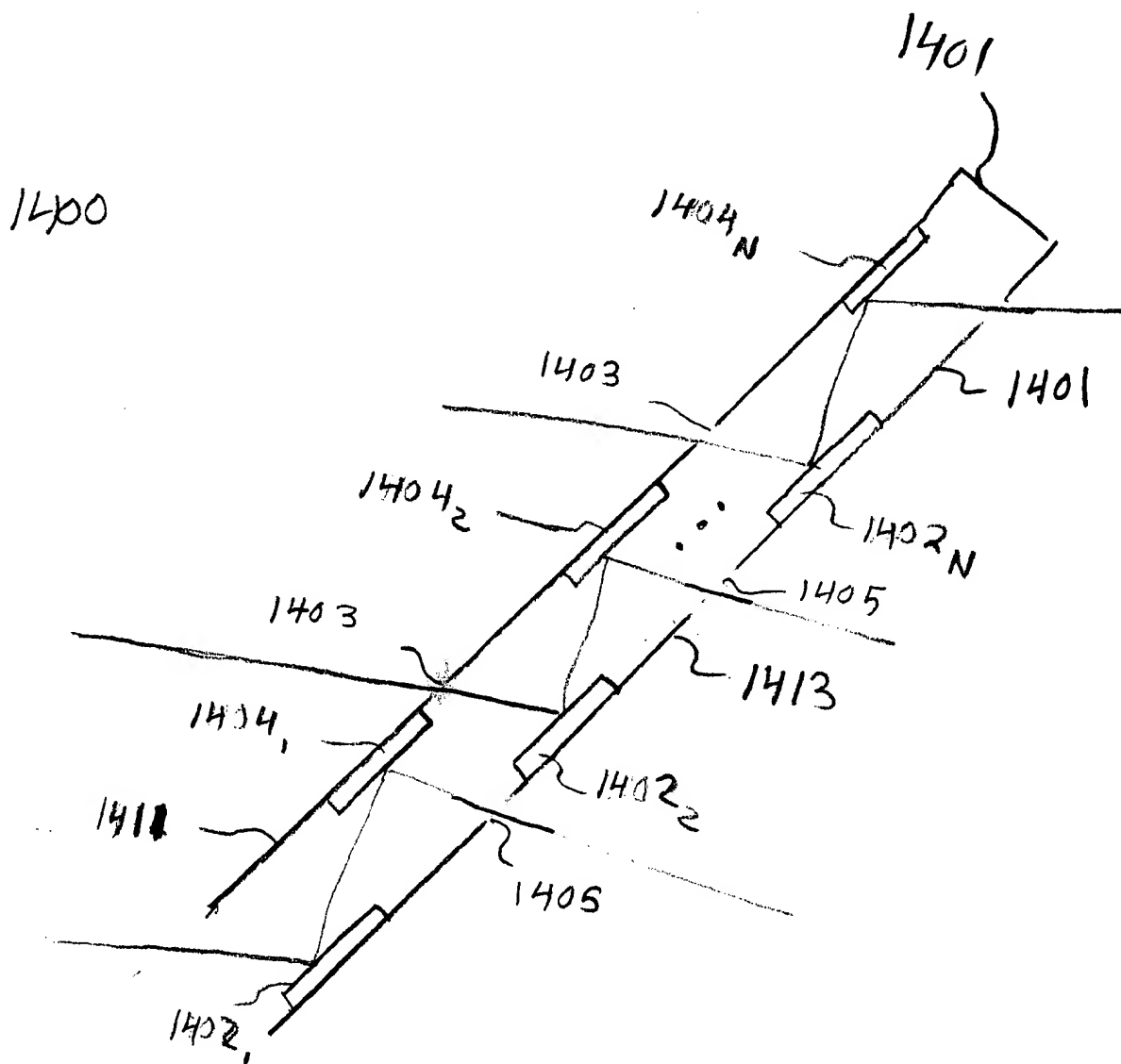

Fig. 14

18/26

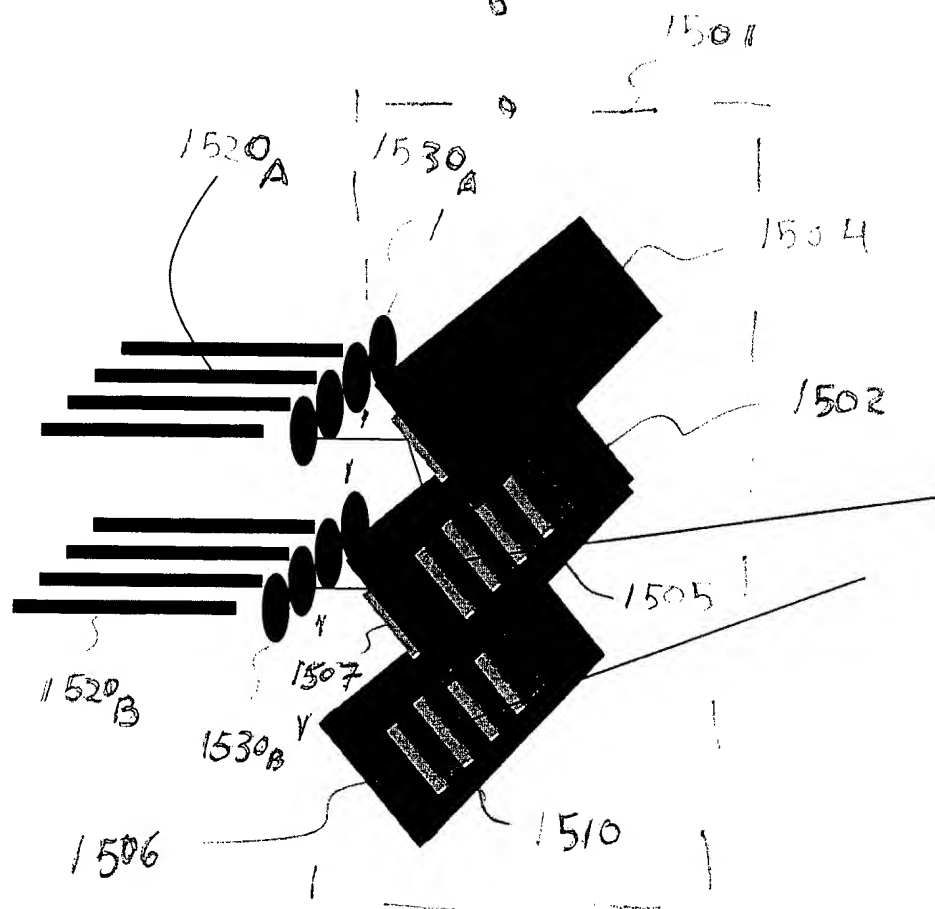

Fig 15

1600

1601

165

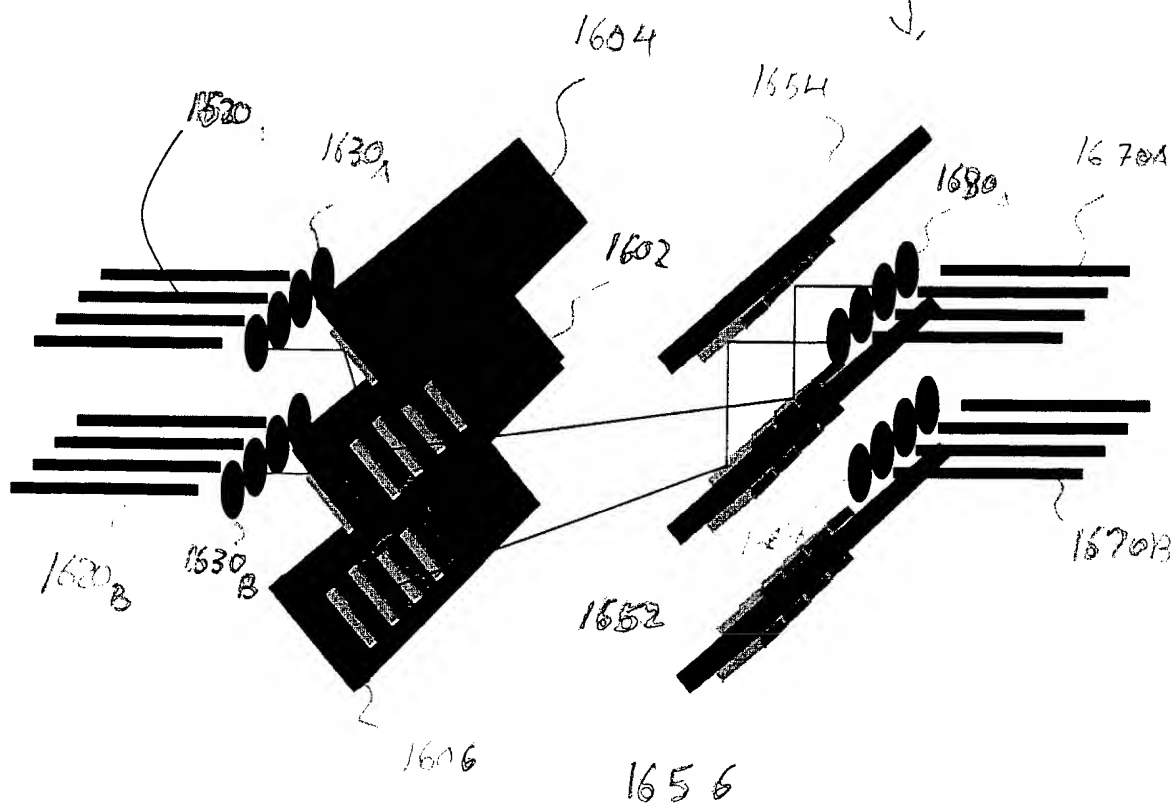

Fig 16

Case	Age	Sex	Occupation	Duration of illness	Site of lesion	Pathological findings	Microscopic findings	Immunohistochemical findings	Diagnosis
1	45	M	Farmer	10 years	Right lower leg	Chronic ulcer	Ulcer with necrosis and inflammation	CD45+, CD68+, CD117+	Chronic ulcer
2	65	F	Housewife	5 years	Left lower leg	Chronic ulcer	Ulcer with necrosis and inflammation	CD45+, CD68+, CD117+	Chronic ulcer
3	75	M	Retired	15 years	Right lower leg	Chronic ulcer	Ulcer with necrosis and inflammation	CD45+, CD68+, CD117+	Chronic ulcer
4	55	F	Teacher	8 years	Left lower leg	Chronic ulcer	Ulcer with necrosis and inflammation	CD45+, CD68+, CD117+	Chronic ulcer
5	60	M	Farmer	12 years	Right lower leg	Chronic ulcer	Ulcer with necrosis and inflammation	CD45+, CD68+, CD117+	Chronic ulcer
6	70	F	Housewife	10 years	Left lower leg	Chronic ulcer	Ulcer with necrosis and inflammation	CD45+, CD68+, CD117+	Chronic ulcer
7	68	M	Retired	18 years	Right lower leg	Chronic ulcer	Ulcer with necrosis and inflammation	CD45+, CD68+, CD117+	Chronic ulcer
8	58	F	Teacher	7 years	Left lower leg	Chronic ulcer	Ulcer with necrosis and inflammation	CD45+, CD68+, CD117+	Chronic ulcer
9	72	M	Farmer	14 years	Right lower leg	Chronic ulcer	Ulcer with necrosis and inflammation	CD45+, CD68+, CD117+	Chronic ulcer
10	62	F	Housewife	9 years	Left lower leg	Chronic ulcer	Ulcer with necrosis and inflammation	CD45+, CD68+, CD117+	Chronic ulcer

20/26

1700

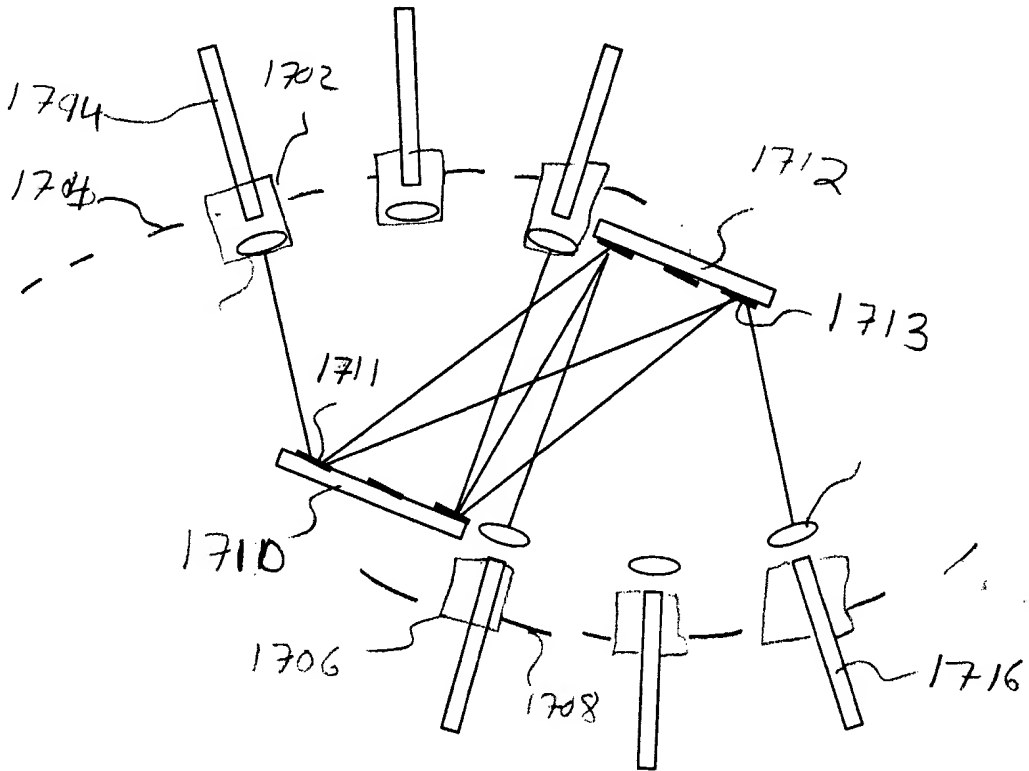

Fig. 17

21/26

1800

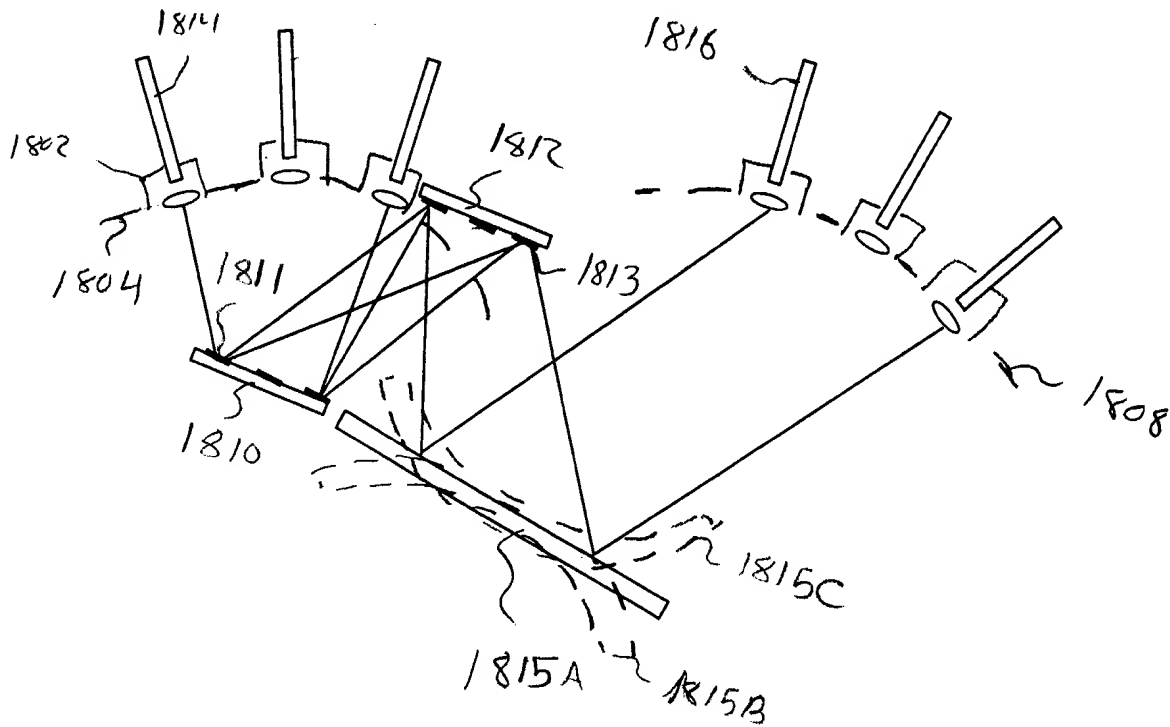

Fig 18

1900

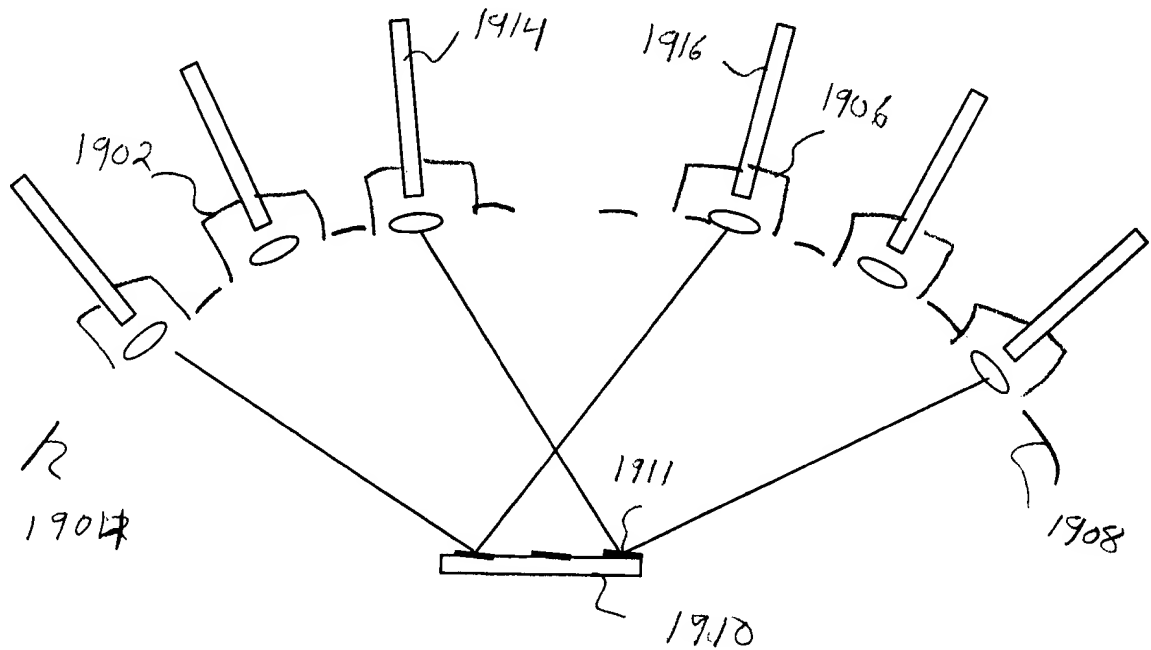

Fig. 19



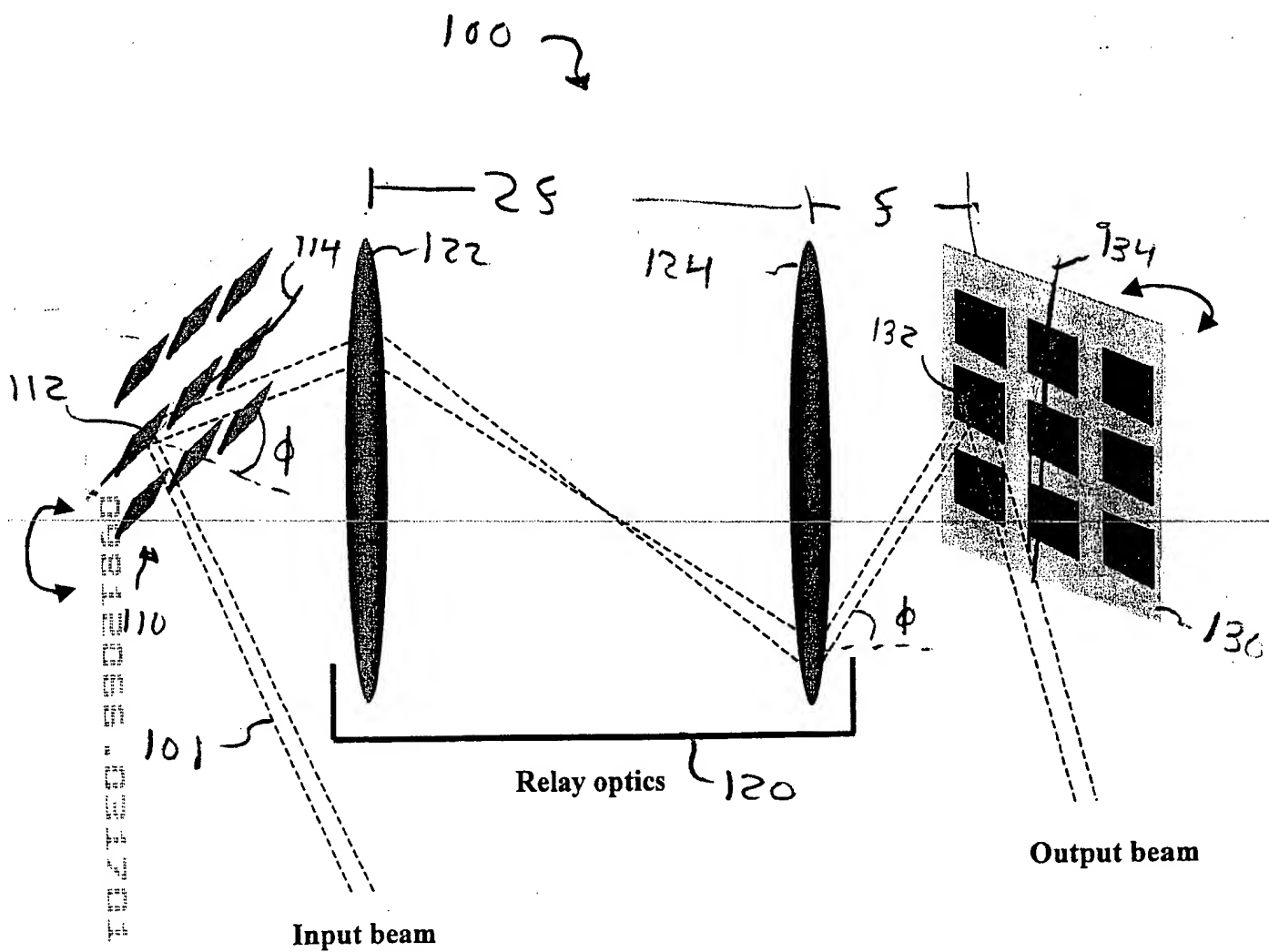

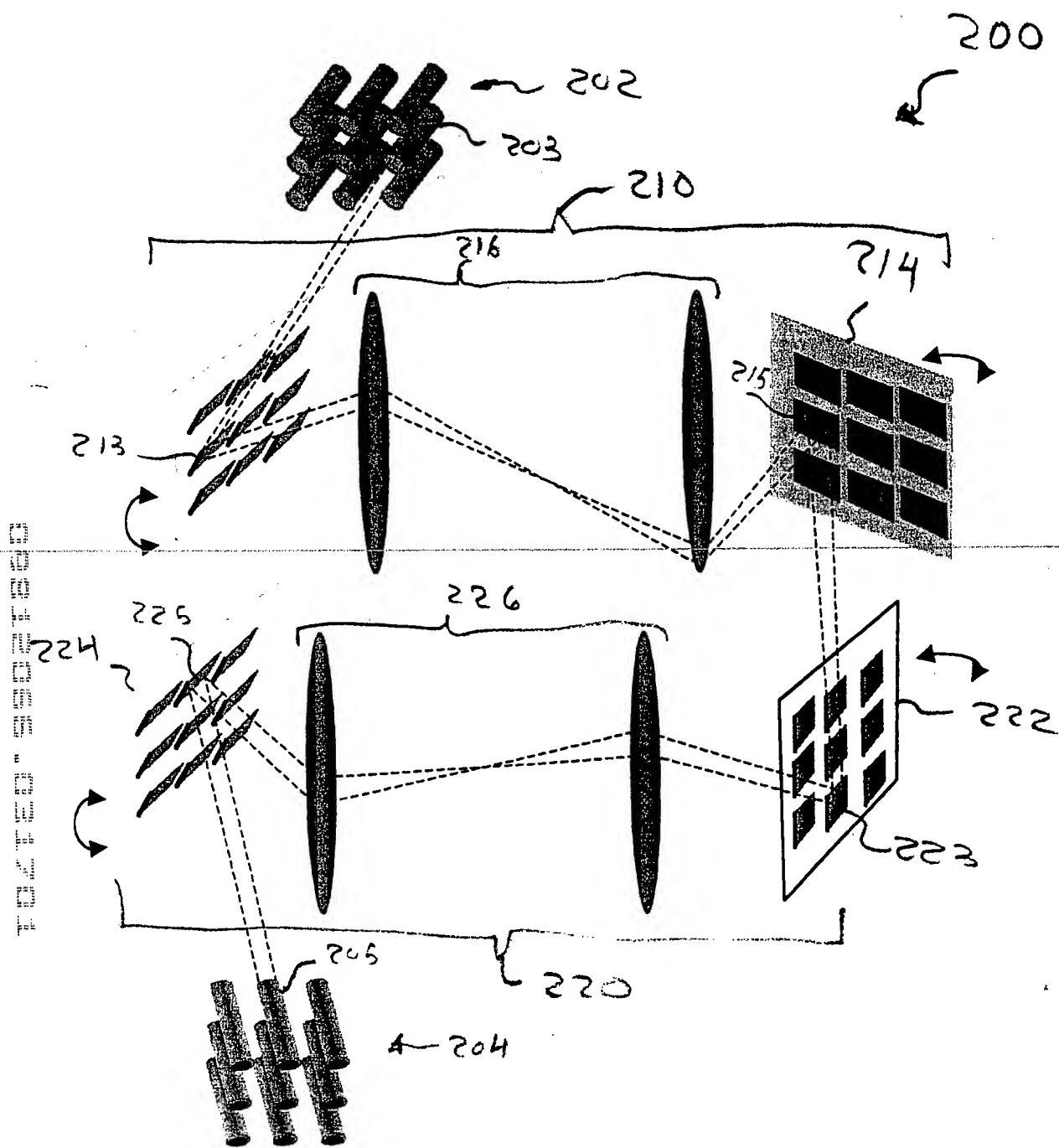

Fig. 21

25/26

Fig. 22

2300



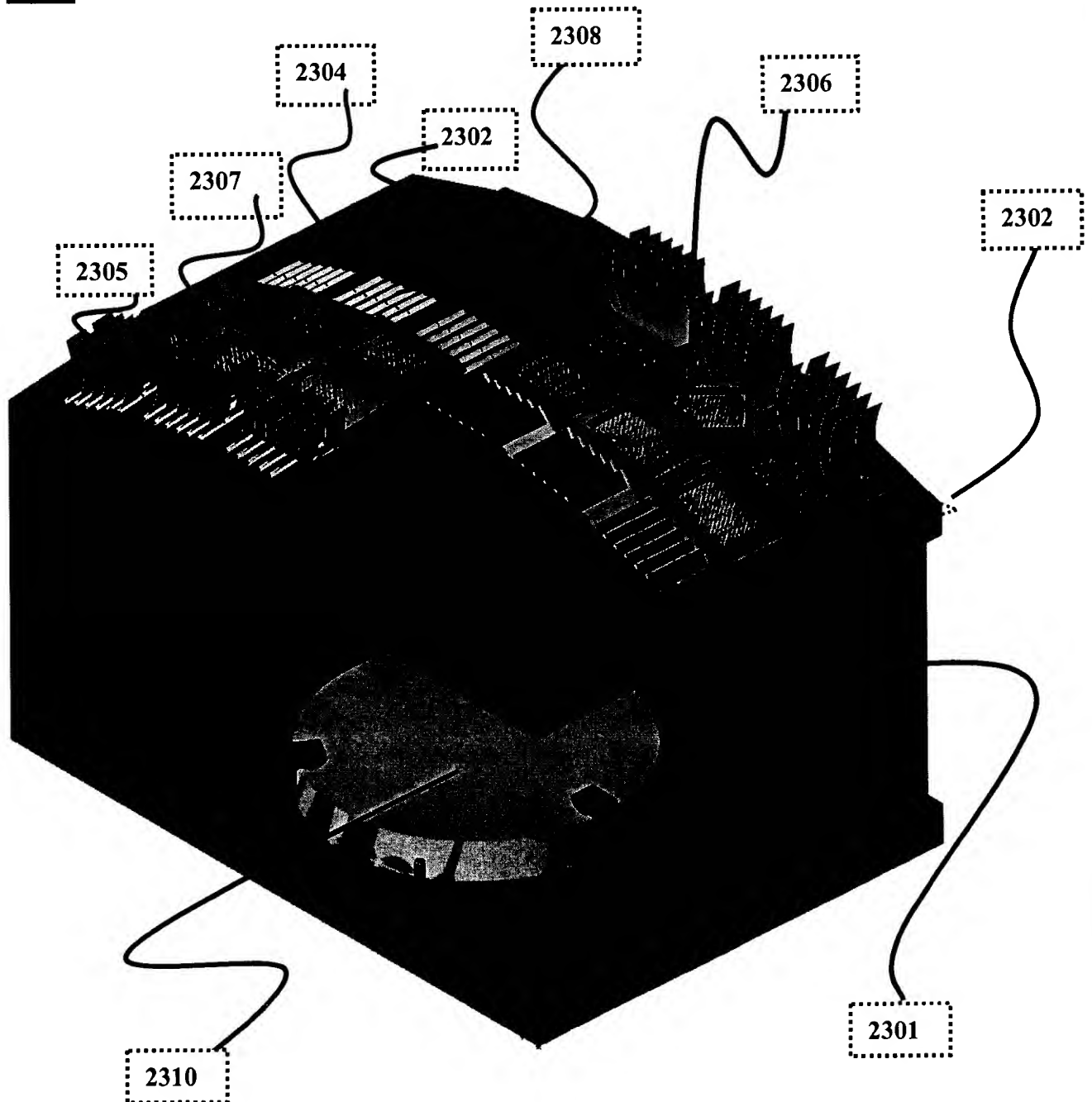

26/26

Fig 23

2300

